

Acknowledgements

The researchers would like to express their very great appreciation to Administrative manager of College of Applied Medical Sciences, King Khalid University (KKU), Saudi Arabia, for giving us chance to conduct the study in radiological center and special thanks for Technical Radiological Staff in the Department for their cooperation.

References

- [1] Iagnocco, A. Imaging the joint in osteoarthritis: a place for ultrasound. *Best Pract Res Clin Rheumatol*. 2010; 24(1): 27-38.
- [2] Van Holsbeeck MT, Kolowich PA, Eyler WR, Craig JG, Shirazi KK, Habra GK, Vanderschueren GM, Bouffard JA. Ultrasound depiction of partial thickness tears of the rotator cuff. *Radiology* 1995; 197 (2):443-446.
- [3] Guermazi A, Burstein D, Conaghan P, Eckstein F, Hellio Le Graverand-Gastineau MP, Keen H, et al. Imaging in osteoarthritis. *Rheum Dis Clin North Am* 2008; 34:645-87.
- [4] Eşen S, Akanırnak U, Aydın FY, Unalan H. Clinical evaluation during the acute exacerbation of knee osteoarthritis: the impact of diagnostic ultrasonography. *Rheumatol Int*. 2013; 33(3):711-7.
- [5] Di Minno MN, Iervolino S, Soscia E, Tosetto A, Coppola A, Schiavulli M, Marrone E, Ruosi C, Salvatore M, Di Minno G. Magnetic resonance imaging and ultrasound evaluation of "healthy" joints in young subjects with severe haemophilia A. *Haemophilia*. 2013; 19(3):e167-73.
- [6] Court-Payen M. Sonography of the knee: intra-articular pathology. *J Clin Ultrasound*. 2004; 32(9):481-90.
- [7] Leahy M. Ultrasound useful for diagnosing meniscal pathology. Annual Meeting of the American Association of Orthopedic Surgeons, 19-23, February, 2013.
- [8] Eric E, Jacobson A, David P, Curtis W, Marnix H. (). Sonographic Detection of Baker's Cysts Comparison with MR Imaging. *American Journal of Radiology*, 2001; 176(2), 373-380.
- [9] Wamy GN, Nanjayan SK, Yallappa S, Bishnoi A, Pickering SA. Is ultrasound diagnosis reliable in acute extensor tendon injuries of the knee? *Acta Orthop Belg*. 2012; 78(6):764-70.
- [10] Bamett S, Ter G, Ziskin M, Nyborg W, Maeda K, Bang J. Current status of research on biophysical effects of ultrasound. *Ultrasound Medical and Biological Journal* 1994; 20(3), 205-218.
- [11] Dalecki, D. (). Mechanical bioeffects of ultrasound. *Annual Review of Biomedical Engineering Journal*, 6(1), 229-248.
- [12] Marnix T, Van H, Patricia A, Kulowich P, William R, Eyler W et al. Ultrasound Depiction of Partial thickness tears of the rotator cuff. *Radiology Journal* 2004; 197(2), 443-446.
- [13] Grassi W, Lamanna G, Farina A, Cervini C. Sonographic imaging of normal and osteoarthritic

cartilage. *Seminars in arthritis and rheumatism journal* 1999; 28(6), 398-403.

- [14] Ian B, Stefano B, Angel B, Michel C, Michel B, Andrew, G., et al. Musculoskeletal ultrasound technical guidelines. Retrieved May 25, 2012, from <http://www.essr.org/html/img/pool/knee.pdf>.
- [15] Valley VT, Stahmer S A. Targeted Musculoarticular Sonography in the Detection of Joint Effusions *Academic Emergency Medicine* 2001; 8(4):361-367.
- [16] Ward EE, Jacobson JA, Fessell DP, Hayes CW, van Holsbeeck M. Sonographic detection of Baker's cysts: Comparison with MR imaging. *AJR Am J Roentgenol* 2001; 176:373-80.
- [17] Naredo E, Cabero F, Palop MJ, Collado P, Cruz A, Crespo M. Ultrasonographic findings in knee osteoarthritis: a comparative study with clinical and radiographic assessment. *Osteoarthritis and Cartilage Journal* 2005; 13(7): 568-74.
- [18] Rasmussen OS. Sonography of tendons. *Scandinavian Journal of Medicine & Science in Sports* 1999; 10(6): 360-364.
- [19] Harry B, Joseph E. Identifying structural hip and knee problems. *Postgraduate Medicine Journal* 1999; 106(7): 55-56.

Authors Profiles



Arabia

Professor Bushra Hussein A. Abdelmalik, MBBS, M.Sc. (UK), M.D. Radiology, Ph.D., Department of Radiology, College of Applied Medical Sciences, University of Hail, Saudi



University, Abha, Saudi Arabia

Elgeili Adam Abdelgadir Yousif, B.Sc. in Radiological Sciences, M.Sc. in Medical Diagnostic Ultrasound, Lecturer, College of Applied Medical Sciences, King Khalid



Khartoum, Sudan.

Dr. Alsafi Ahmed Abdalla, B.Sc., Radiology M.Sc., Ph.D. Medical Diagnostic Ultrasound Associate professor, College of Medical Radiological Sciences, Sudan University,

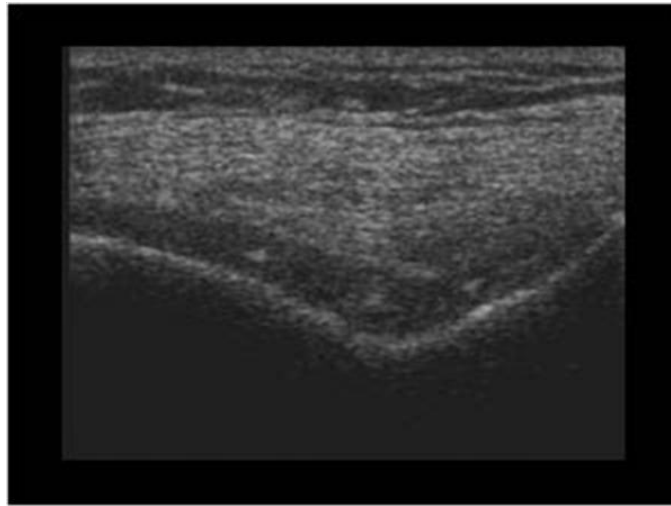

Figure 7: Knee joint Cartilage calcifications Ultrasound



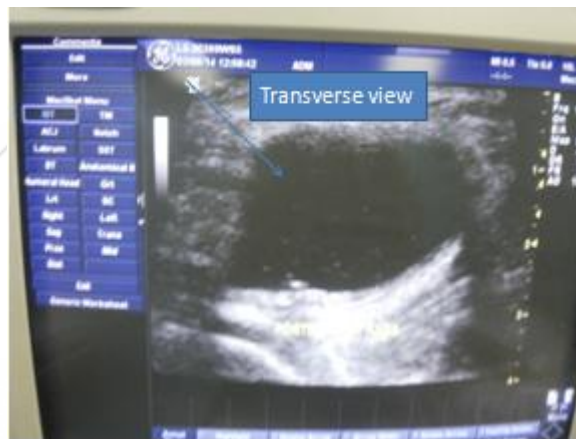

Figure 8: Show Knee joint Baker's cyst, Ultrasound Transverse view

